HCM screening within health programme

Participating clubs: Maine Coon-katten, Sällskapet Sibirisk Katt, Skogkattslingan, Rex United, Skogkattklubben Birka, Rasclub Maine Coon, Scandinavian Ragdoll Club, Birmasällskapet
Visit <http://www.pawpeds.com/healthprogrammes/> for more information

Patient Information		Owner's name Cécile Heymans
Cat's registered name Fibuline de Lailoken F*		Address 222 Clos des Arolles
Registration number LOOF 20M.1703		Postcode/City/State 74130 Bonneville
ID number, microchip or tattoo 250268500465411		Country France
Race Chat des Forêts Norvegiennes		Phone (including country code) +33 608767942
☐ Male ☒ Not altered ☒ Female ☐ Altered		Email hibernia@hibernia-cattery.net
Born (year-month-day) 2010/10/06		I am aware that the results will be retained for the records of Maine Coon-katten. I authorize Maine Coon-katten to publicly release all results from this form Signature   Date 18-6-2016
Sire IC HOTMARKEN'S TEREK		
Dam VIVIAN LEIGH DE LAILOKEN		

Examination		Examination date (year-month-day) 2016/06/18	
Sedated ☐ Yes, with: ☒ No		Examination equipment Sonosite Edge	
Weight <u>3.860</u> kg Heart rate <u>185</u> bpm ☐ Dehydrated ☐ Pregnant ☒ Lactating ☐ Other, describe	Auscultation: ☒ Normal ☐ Gallop ☐ Murmur, characteristics Grade: I II III IV V VI ☐ Dynamic ☐ Static Timing: ☐ Systolic ☐ Diastolic ☐ Both ☐ Continuous Location: ☐ Left apex (sternum) ☐ Left Base ☐ Other, describe		
IVSd <u>4.3</u> ☐ cm ☒ mm ☒ M-mode ☐ 2-D LVIDd <u>17.8</u> ☒ M-mode ☐ 2-D LVFWd <u>4.1</u> ☒ M-mode ☐ 2-D IVSs <u>6.8</u> ☒ M-mode ☐ 2-D LVIDs <u>3.7</u> ☒ M-mode ☐ 2-D LVFWs <u>6.7</u> ☒ M-mode ☐ 2-D SF <u>51</u> Ao <u>10</u> ☐ M-mode ☒ 2-D LA <u>9.4</u> ☐ M-mode ☒ 2-D LA/Ao <u>0.9</u>	Subjective left atrial size ☒ Normal ☐ Mild enlargement ☐ Moderate enlargement ☐ Severe enlargement Systolic anterior motion of the mitral valve ☐ yes ☒ no If yes, LV outflow tract flow velocity (Doppler) _____ End-systolic cavity obliteration ☐ yes ☒ no Papillary muscles ☒ Normal ☐ Abnormal, moderate enlargement ☐ Abnormal, severe enlargement		

Assessment (based on phenotype)	Comments
☒ Normal ☐ Equivocal ☐ HCM ☐ Mild ☐ Moderate ☐ Severe ☐ Other, describe	

Veterinarian	Veterinarian's name, clinic's name and address Dr GRAFF J-F D.I.U. Echodoppler Cardiaque Clinique Vétérinaire Lafayette 9 Rue Thomas Ruphy F - 74000 Annecy www.cliniquelafayette.com
Cat's identity verified ☒ yes ☐ no, describe why not Jean-Frédéric GRAFF Signature  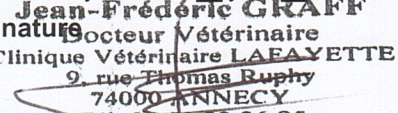 Date 2016/06/18 Clinique Vétérinaire LAFAYETTE 9, rue Thomas Ruphy 74000 ANNECY Tél. 04 50 23 36 95	

For registration of the result, the veterinarian shall send a copy of this form to:
Maine Coon-katten, c/o Anne Jensen, Tingerupvej 17, DK-4330 Hvalsø, Denmark